órgão vestibular

Slides de apoio ao estudo do órgão vestibular e coclear – FMV - GAP

Slides de apoio ao estudo do órgão vestibular e coclear – FMV - GAP





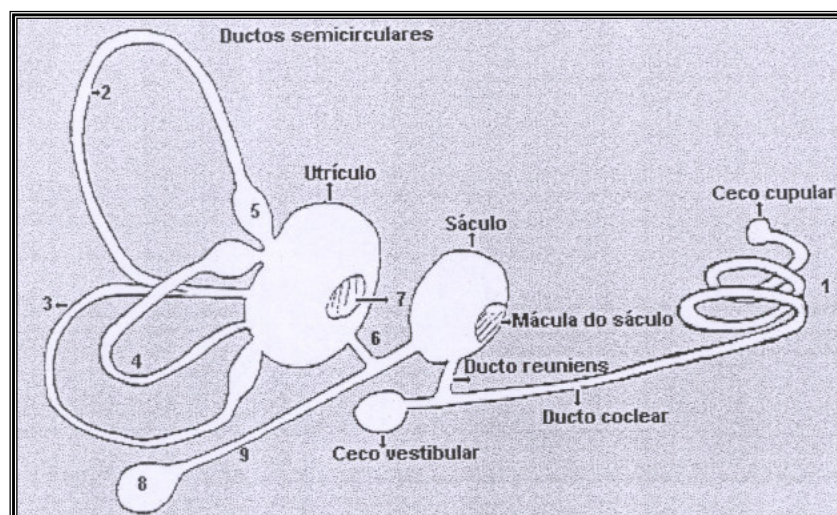

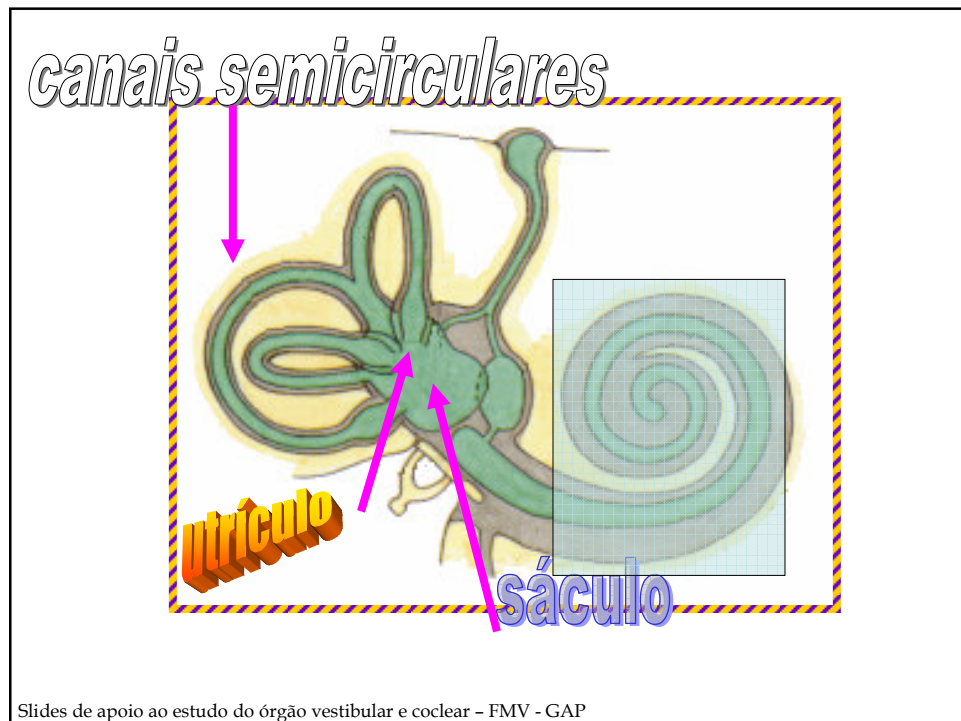

Nas ampolas dos ductos semicirculares
cristas são revestidas de neuroepitélio
e projectam pêlos para as cúpulas

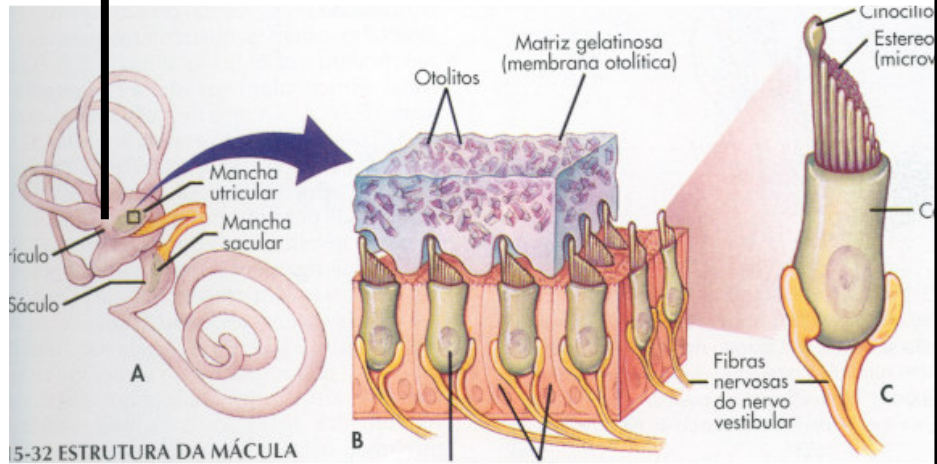

Slides de apoio ao estudo do órgão vestibular e coclear - FMV - GAP

Slides de apoio ao estudo do órgão vestibular e coclear - FMV - GAP

órgão auditivo

ouvido externo, médio e interno



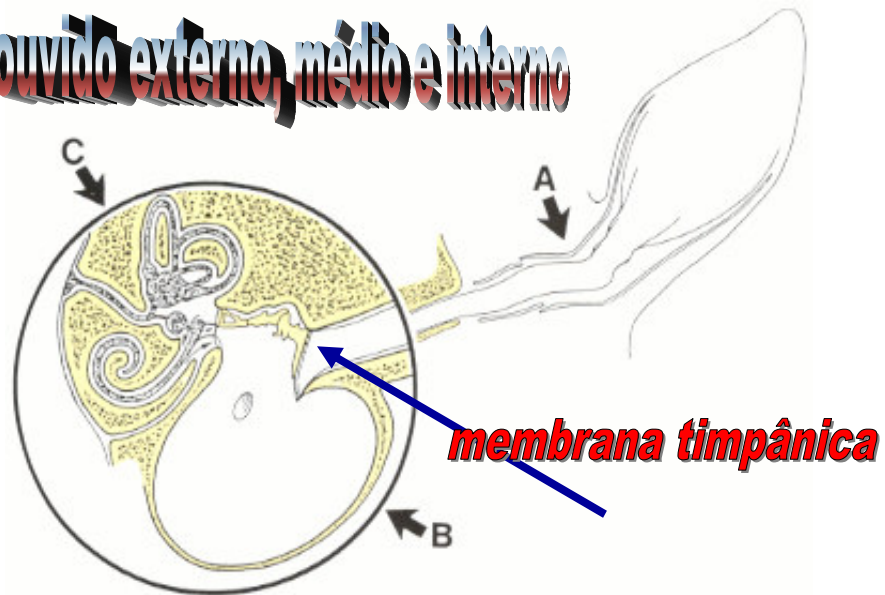

Slides de apoio ao estudo do órgão vestibular e coclear - FMV - GAP



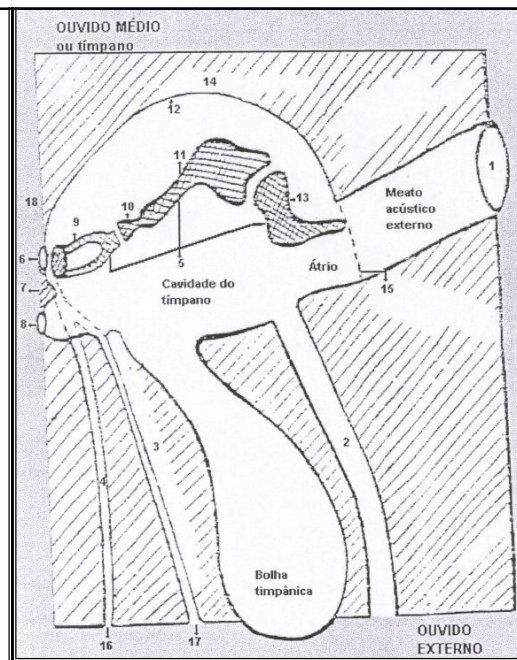

Slides de apoio ao estudo do órgão vestibular e coclear - FMV - GAP

OUVIDO MÉDIO

bolsa gular
nos cavalos



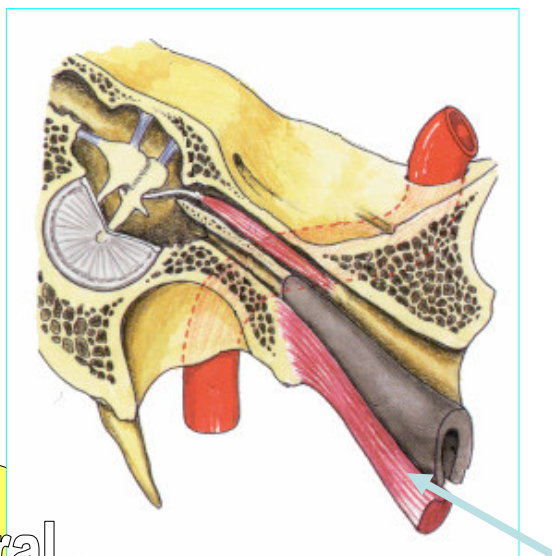

TUBA AUDITIVA

Slides de apoio ao estudo do órgão vestibular e coclear - FMV - GAP





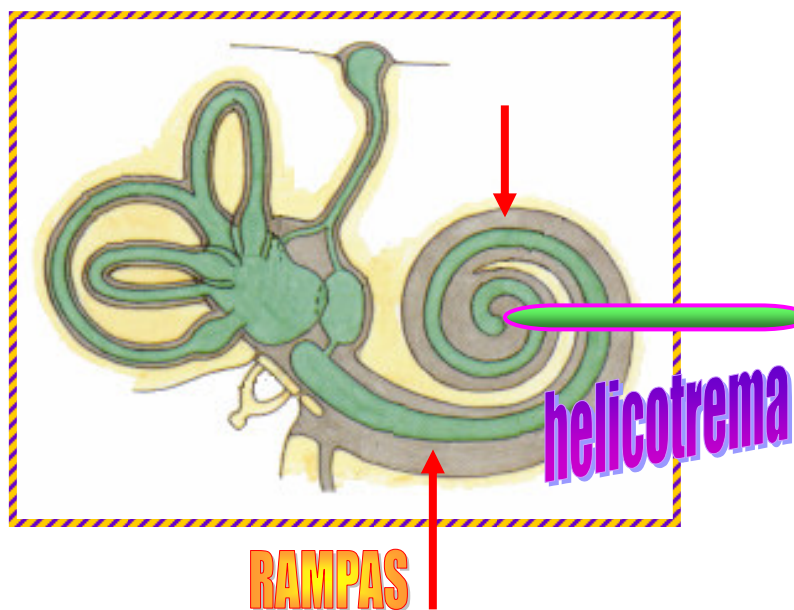

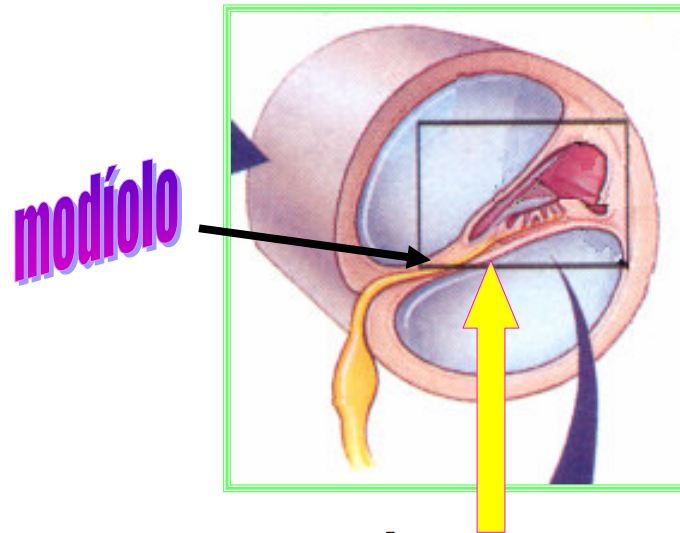

LAMINA ESPIRAL ÓSSEA





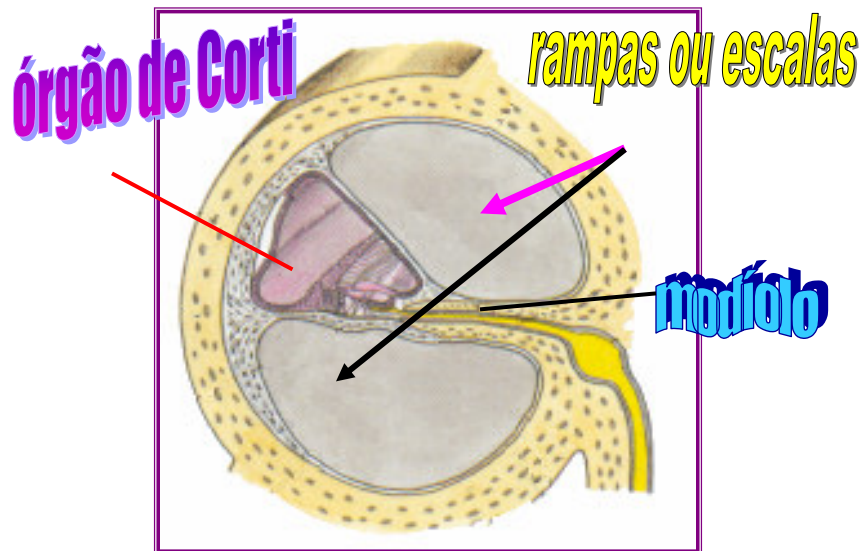

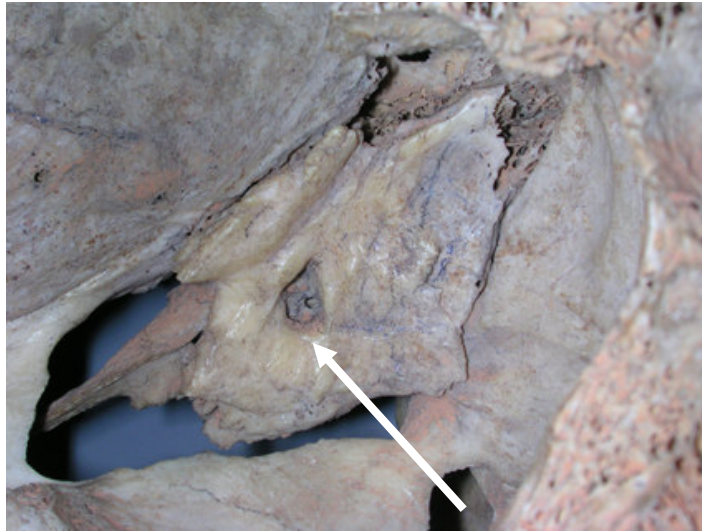

MEATO ACÚSTICO INTERNO

Slides de apoio ao estudo do órgão vestibular e coclear - FMV - GAP